Brachial Plexus Injury

Andrew Blount MD



What are peripheral nerves?

- Wiring for our body
- All muscles, all sensation
- Nerves = axons + covering
- Motor
- Sensory
- Autonomic (pain and temperature)

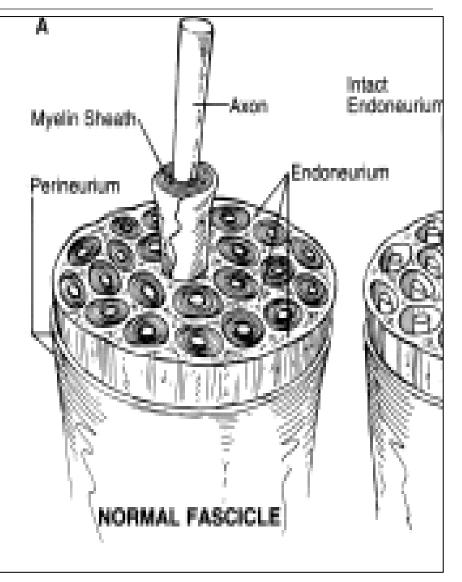

Classifying Nerve Injury

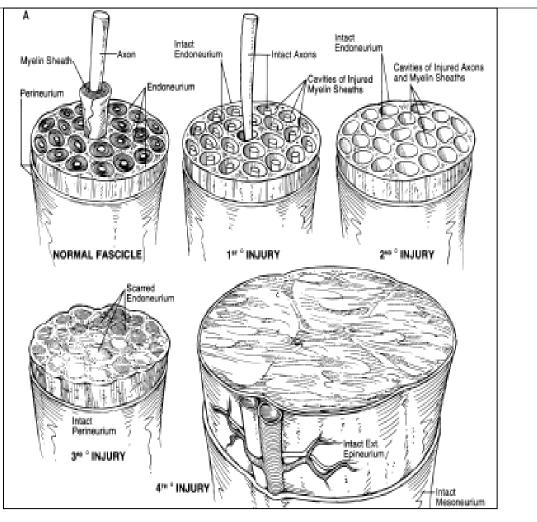

Myckatyn, et al, Grabbe and Smiths Plastic Surgery, 6th ed, 2007.

Peripheral Nerves in Plastic Surgery

- Nerve Repair
- Neuroma Resection
- Nerve Graft
- Nerve Decompression
- Nerve Transfers for Brachial Plexus Injury

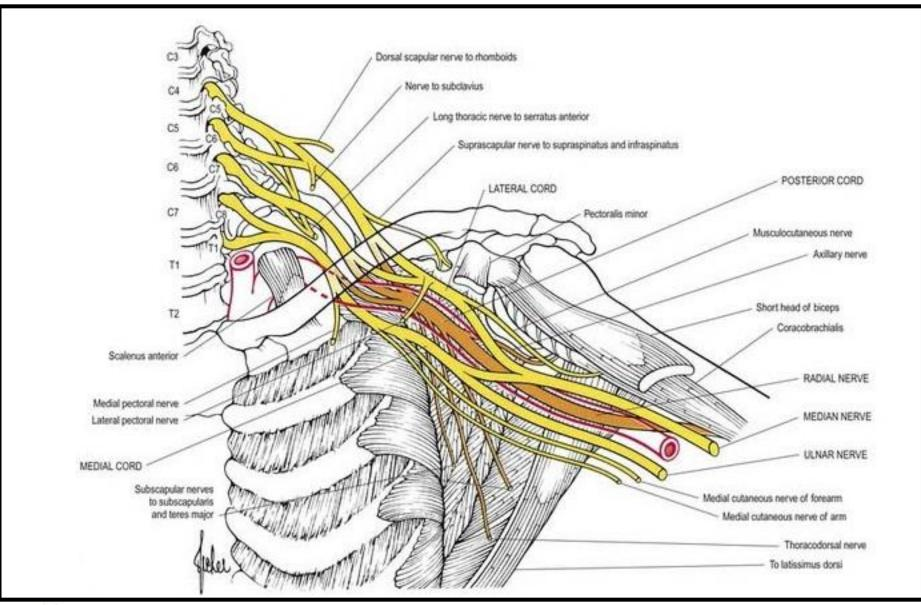

Mechanism

- Blunt
 - Majority of patients
 - MVA, MCC, fall
- Sharp
 - Stab, etc
 - Immediately explore
- Projectile
 - Small caliber: Delayed treatment similar to blunt
 - Thermal injury, contusion

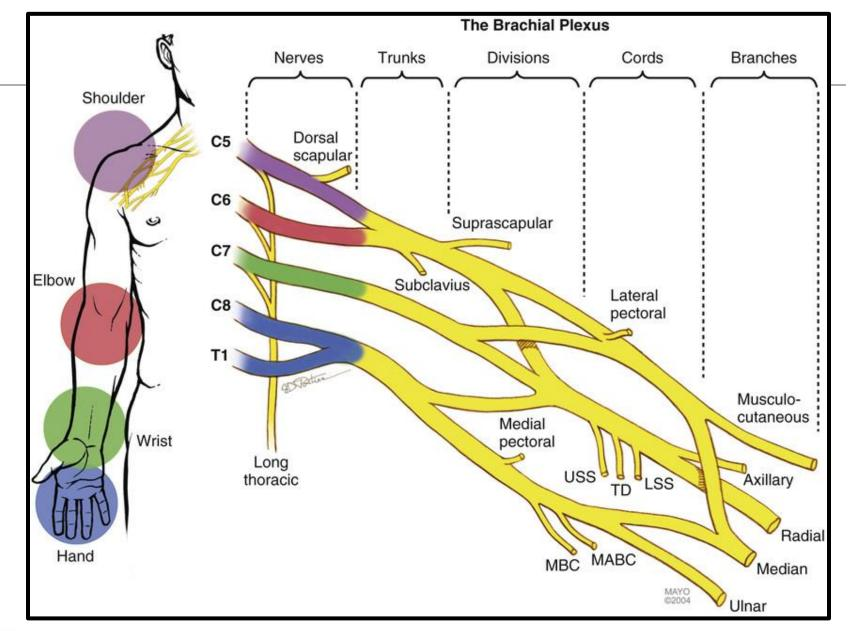

oignity Health Medical Group

Ouch





Ouch

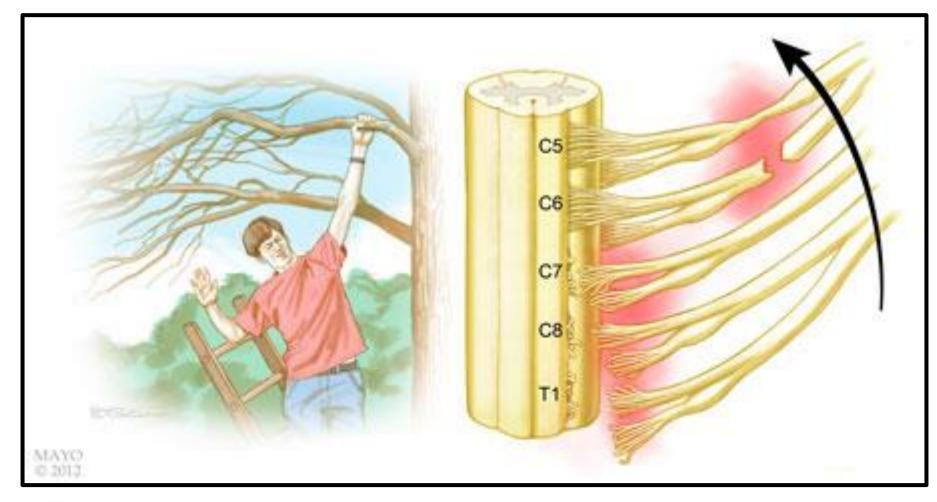

😽 Dignity Health Medical Group

Blunt Trauma

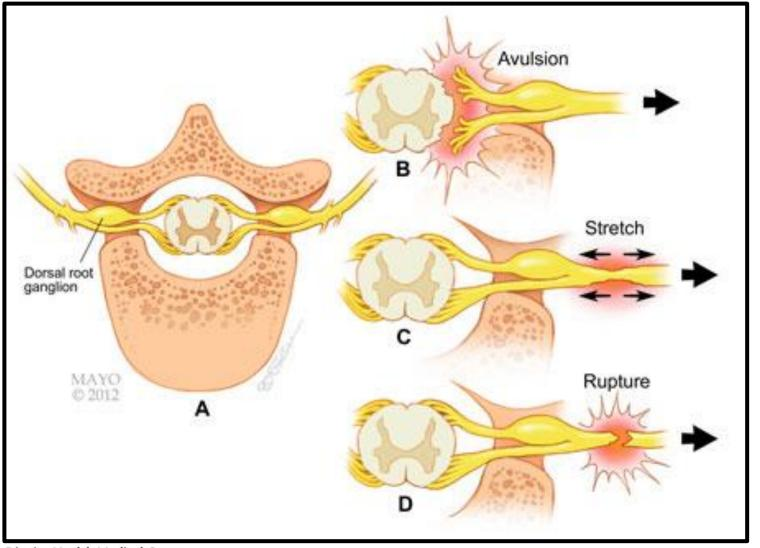

😽 Dignity Health Medical Group

Why transfer a nerve?

- Direct repair of plexus poor outcomes
- Target too far
- Borrow from Peter to pay Paul
- Expendable local nerves \rightarrow close target/quick re-innervation

Nerve Transfer to Biceps Muscle Using a Part of Ulnar Nerve for C5–C6 Avulsion of the Brachial Plexus: Anatomical Study and Report of Four Cases

C. Oberlin, MD, D. Béal, MD, S. Leechavengvongs, MD, A. Salon, M. C. Dauge, MD, J. J. Sarcy, MD, Paris, France

- Case 1 (C5,6 in 29yo)
 - 2 yr Biceps flexion MRC 4
- Case 2 (C5,6 in 28yo)
 - 6mo biceps flexion MRC 3
- Case 3 (C5,6 in 29yo)
 - 14mo MRC 4
- Case 4 (C5,6 in 18yo)
 - 10mo MRC 4

Oberlin, JHS, 1994

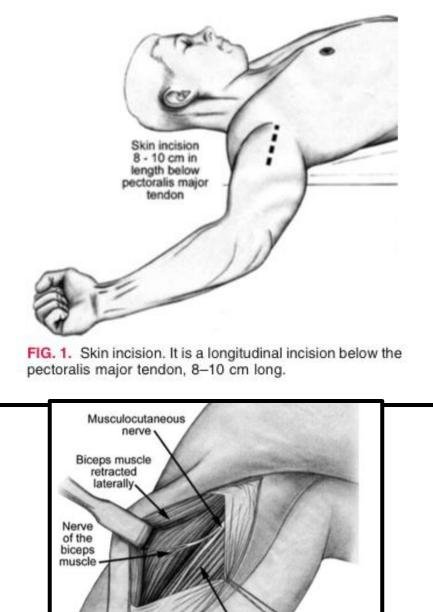

Fascia retracted

Coracobrachialis muscle

Accessory to suprascap/radial to axillary

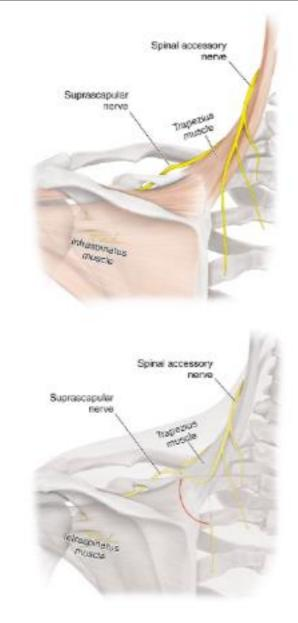

50

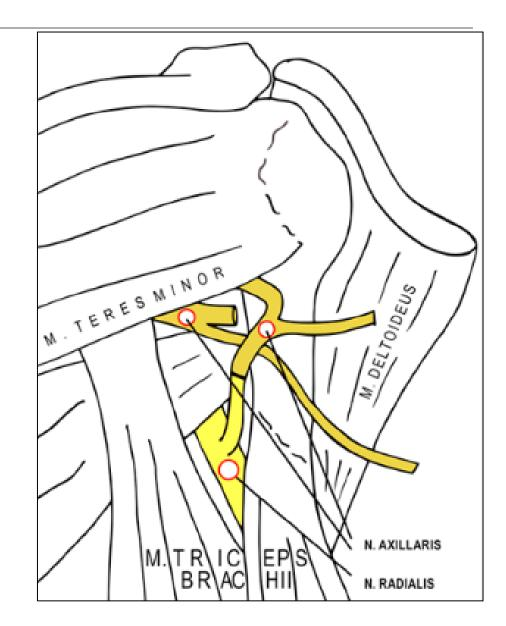

Nerve transfers for restoration of finger flexion in patients with tetraplegia

Jayme A. Bertelli, MD, PhD,^{1,2} and Marcos F. Ghizoni, MD, MSc²

¹Center of Biological and Health Sciences, Department of Neurosurgery, University of the South of Santa Catarina (Unisul), Tubarão; and ²Department of Orthopedic Surgery, Governador Celso Ramos Hospital, Florianópolis, Santa Catarina, Brazil

- Donor nerve
 - Nerve to brachialis in 8
 - Nerve to BR in 4
 - Nerve to ECRB in 5 preferred
- Recipient nerve
 - AIN in 9
 - Median motor in mid-arm in 8

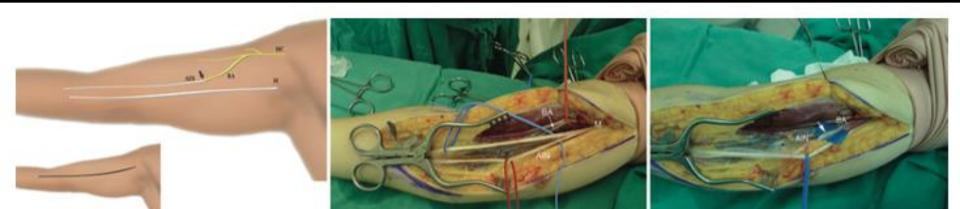

AIN to Ulnar Motor

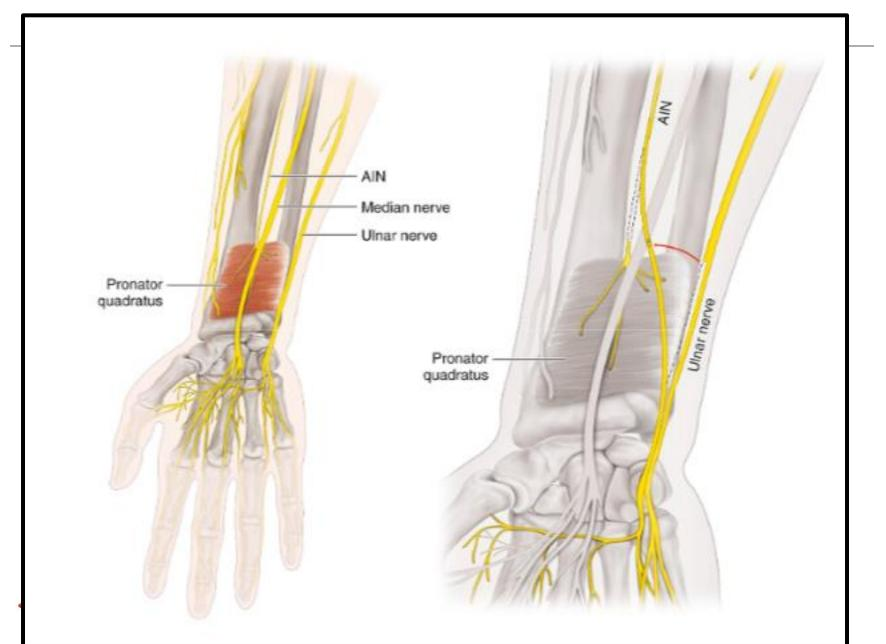

Ulnar (FCU) to AIN

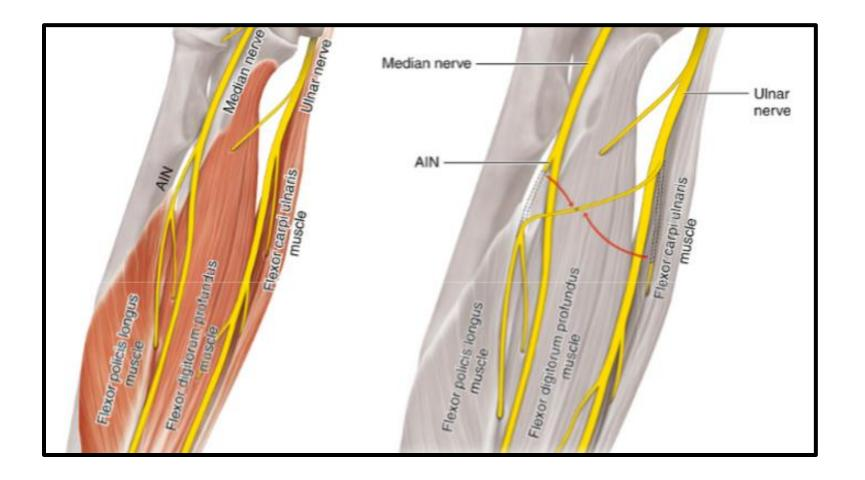

Median to radial

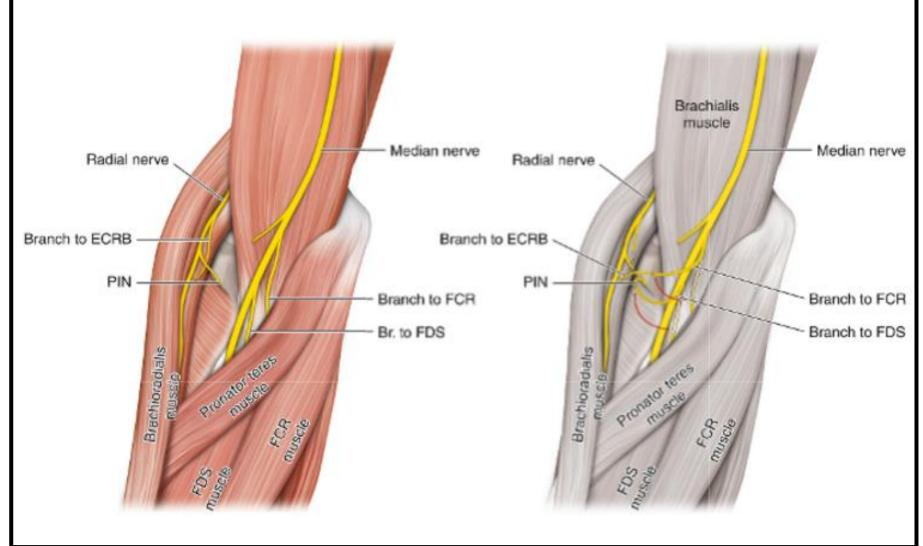

Femoral to Obturator

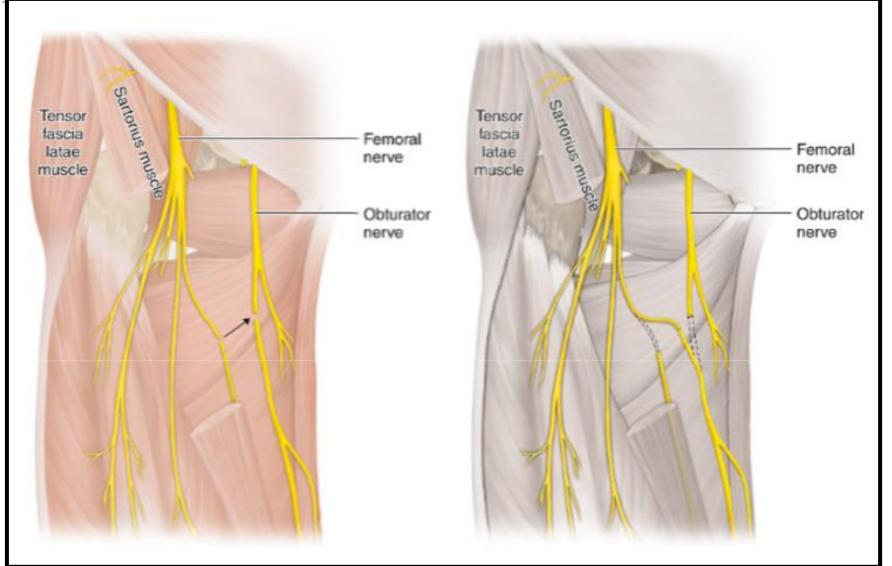

Tibial to peroneal

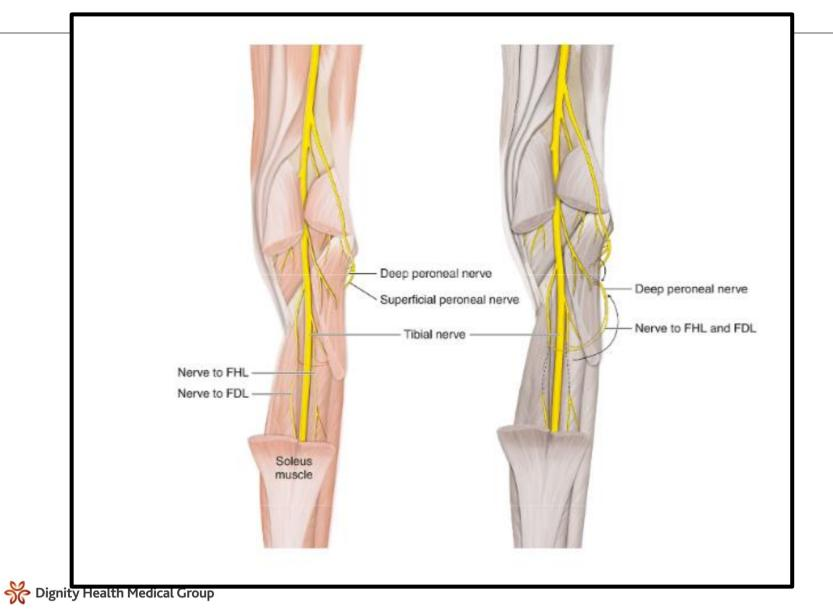

Motor Deficit	Recipient Nerve(s)	Donor Nerve(s)
Elbow flexion	Biceps, brachialis branches of MCN	Ulnar nerve fascicle to FCU Median nerve fascicle to FDS/PL/FCR
Elbow flexion	MCN	Medial pectoral nerve branches
Elbow flexion	MCN	Thoracodorsal nerve
Elbow flexion	MCN	Distal accessory nerve
Elbow flexion	MCN	Intercostal nerves
Shoulder abduction/external rotation	Suprascapular nerve	Accessory nerve (distal end-to-end or end-to-side with neurectomy and proximal crush injury) ³³ * Pectoral fascicle of C7, middle trunk
Shoulder abduction	Axillary nerve	Medial triceps branch
Shoulder abduction	Axillary nerve	Medial pectoral nerve
Shoulder abduction	Axillary nerve	Thoracodorsal nerve
Shoulder abduction	Axillary nerve	Intercostal nerves
Scapular winging/instability	Long thoracic nerve	Thoracodorsal nerve†
Scapular winging/instability	Long thoracic nerve	Pectoral fascicle of C7, middle trunk†
Scapular winging/instability	Long thoracic nerve	Intercostal nerves
Intrinsic hand	Deep motor branch/fascicle of ulnar nerve	Distal AIN
Pronation	Pronator teres branches of median nerve	ECRB branch of radial nerve FDS or FCR/palmaris longus branch of median nerve
Wrist, finger extension	ECRB, PIN branches of radial nerve	FDS, FCR/PL branches of median nerve*
Finger flexion Elbow extensio Nerv	e Transfers: Indica	tions, Techniques,
Elbow extensio	and Outc	omes

Care Providers

- Assessment
 - Motor difficulty at shoulder, elbow, wrist, fingers
 - Shoulder shrug
 - Arms above head
 - Flex and extend elbow
 - Flex and extend wrist
 - Full fist
 - BILATERAL EXAM
 - Xrays for any tender areas or abnormal ROM



Care Providers

- Assessment
 - Sensory changes at fingers
 - Palm side digits
 - Index Median nerve
 - Pinky Ulnar nerve
 - Facial exam
 - Ptosis, miosis, anhydrosis
 - CXR elevated hemidiaphragm
 - MRI neck spinal roots

Thanks!



💏 Dignity Health Medical Group

ARIZONA ACADEMY OF THE PERFORMING ARTS